**A**



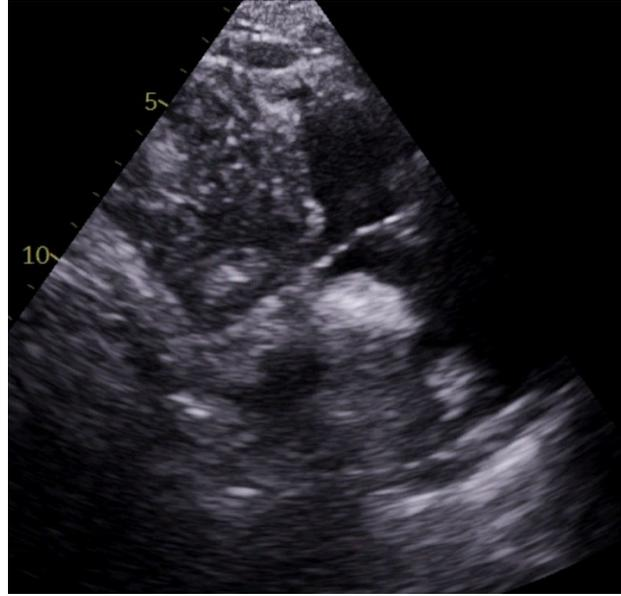

**B**

**Figure 1** Transthoracic echocardiogram TTE. (A) Modified apical four-chamber view showing a right atrial mass (arrow). (B): Right ventricle inflow view showing a large mass protruding into the tricuspid valve annulus (arrowhead).