

Figure legends



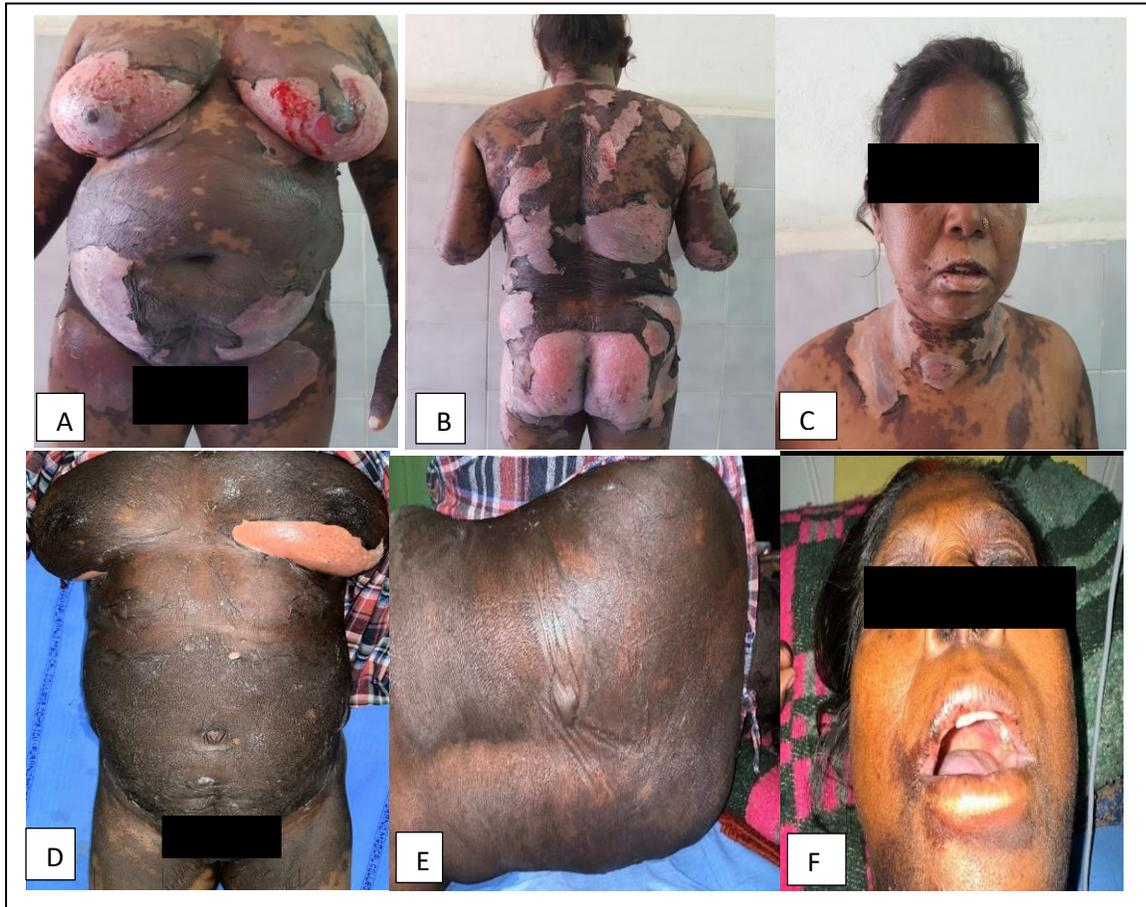

Fig 1A-C shows mucocutaneous involvement in the first episode of TEN 3 years back which was more severe as compared to the second (recent) episode as shown in Fig 1D-F.